Submandibular gland - histology

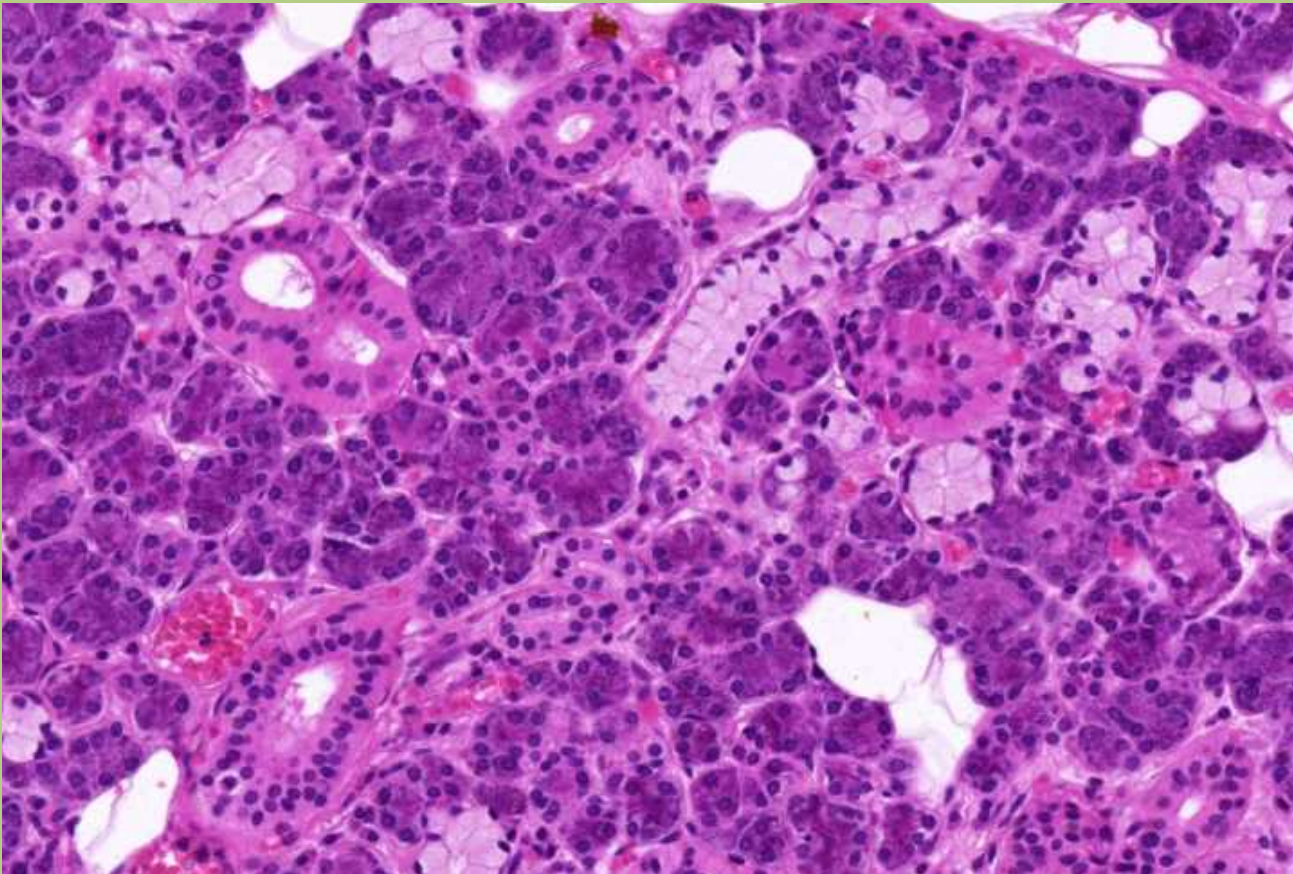

- mixed gland
- mostly serous acini
- Gianuzzi's demilunes

Submandibular gland - histology

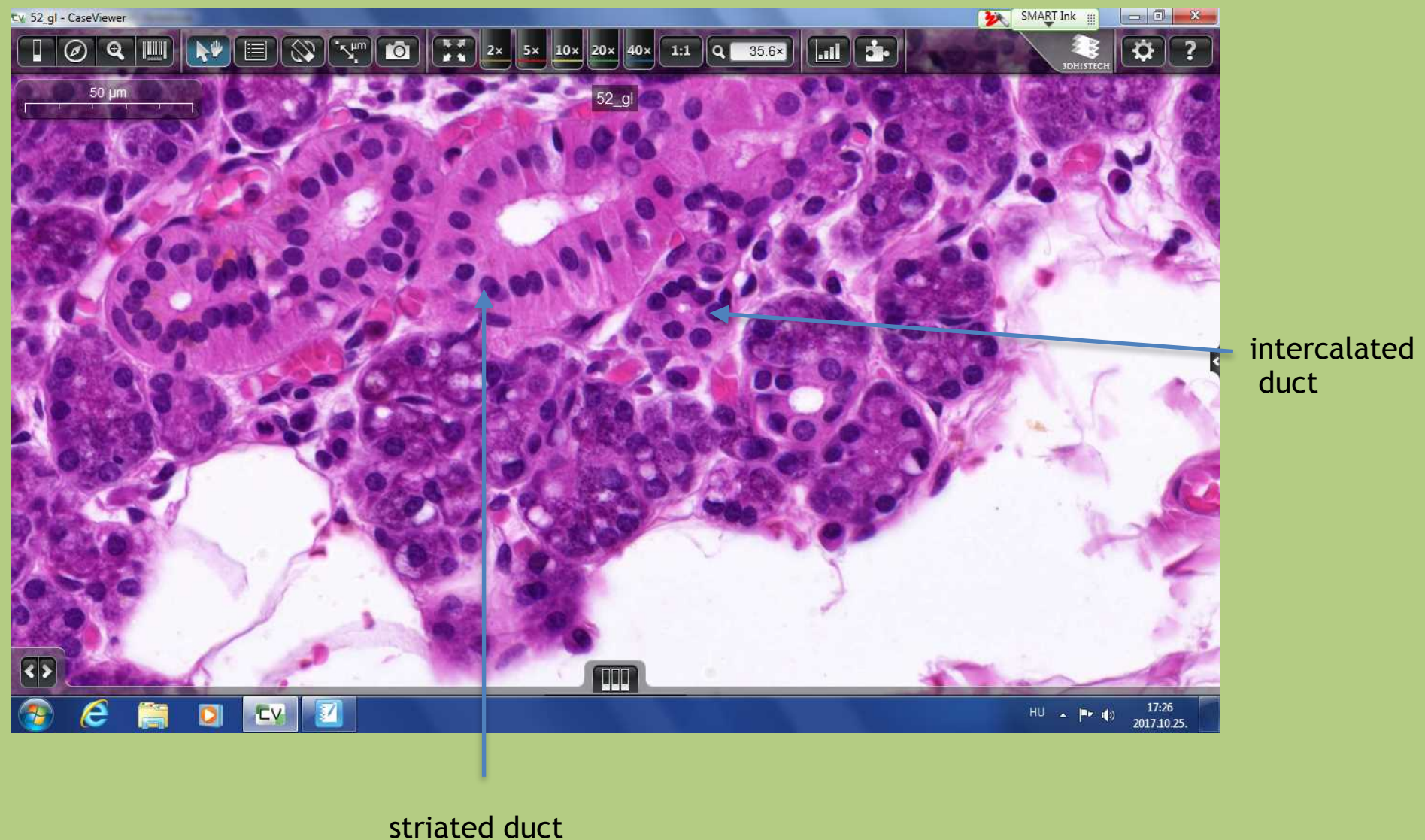

Submandibular gland - histology



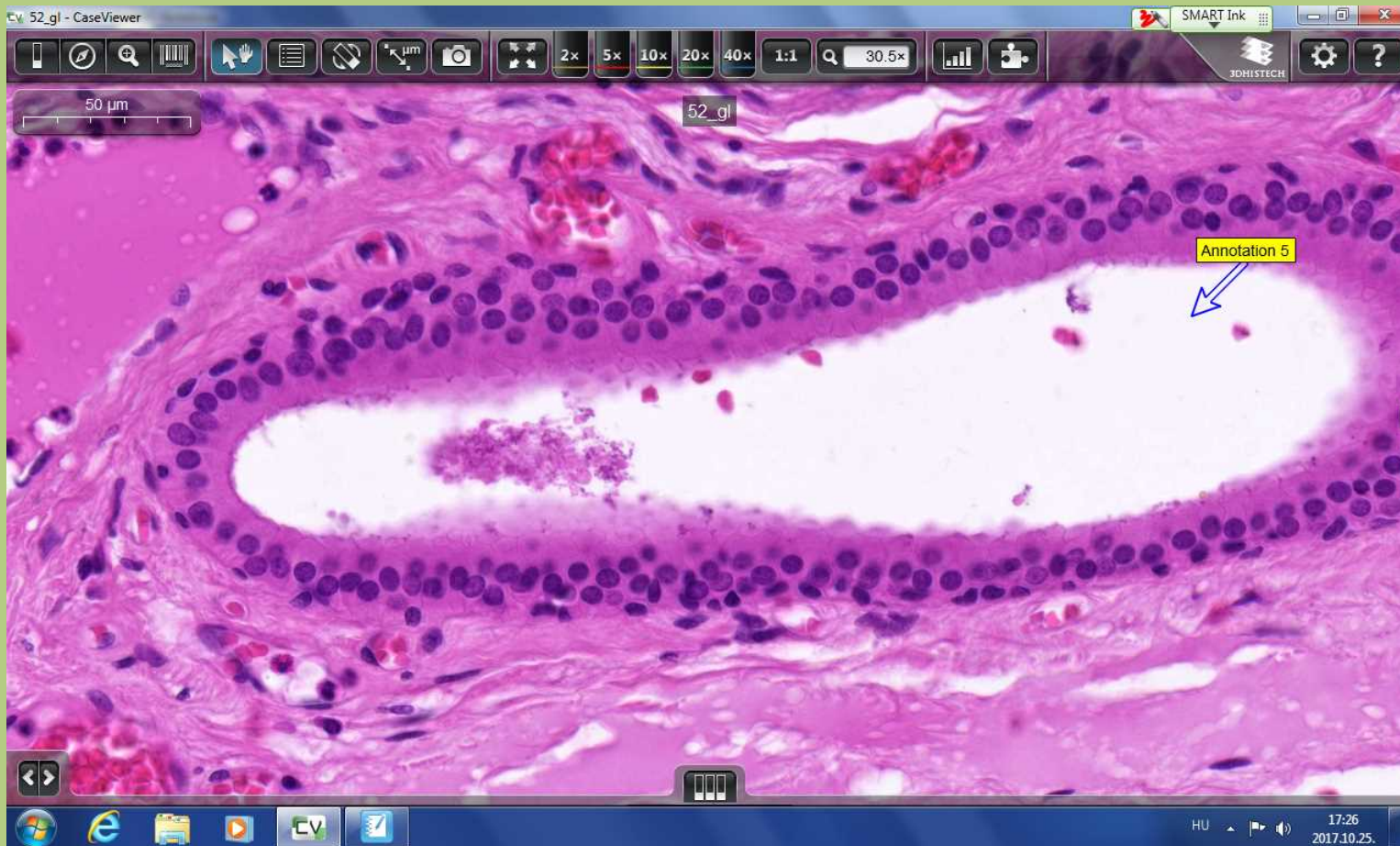

interlobular duct

Sublingual gland - histology



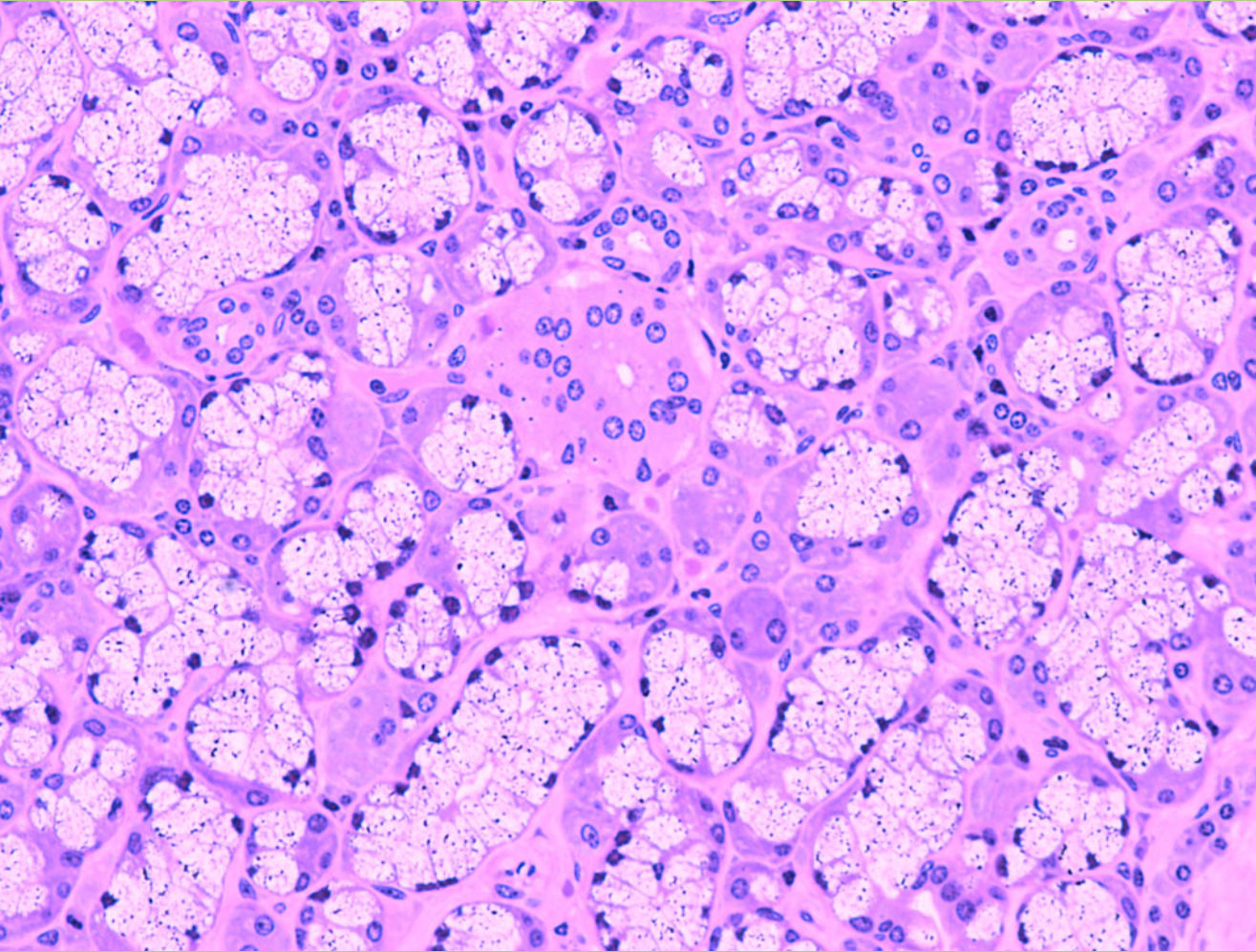

- mixed gland
- mostly mucous acini
- Gianuzzi's demilunes

Parotid gland - histology



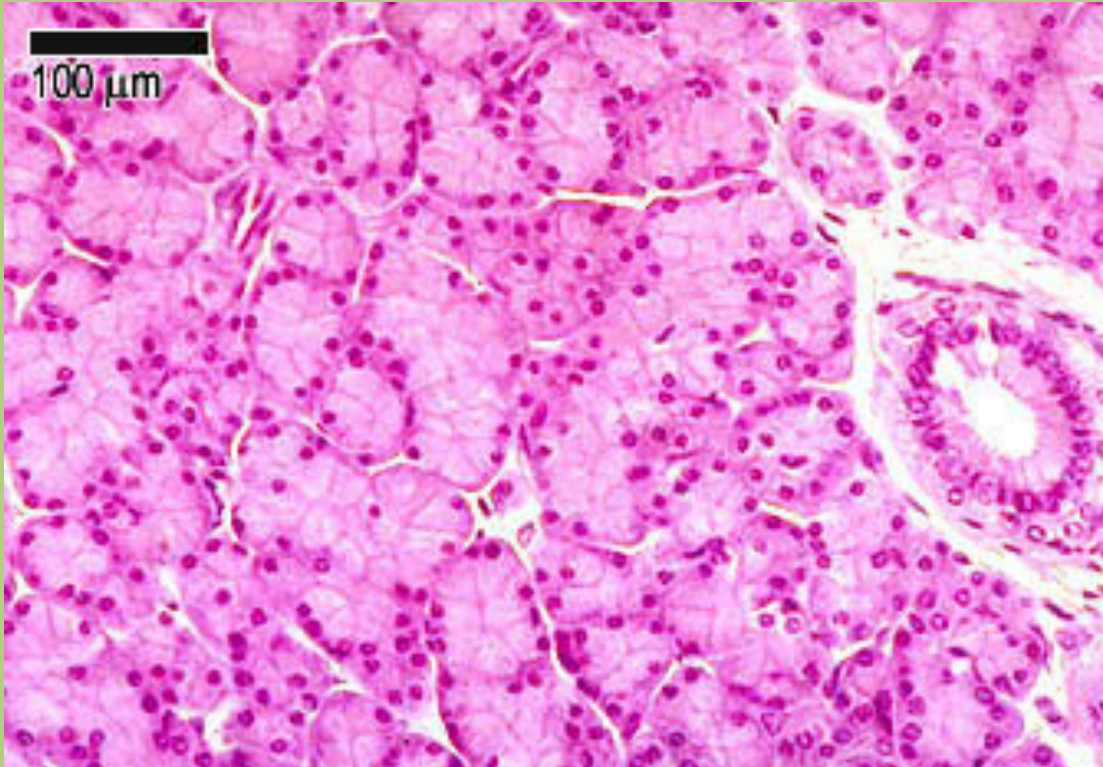

- completely serous gland